Lung Ultrasound Performed by Primary Care Physicians for Clinically Suspected Community-Acquired Pneumonia: A Multicenter Prospective Study

Francisco Javier Rodríguez-Contreras, MD, PhD

Antonio Calvo-Cebrián, MD Juncal Díaz-Lázaro, MD Miguel Cruz-Arnés, MD Fernando León-Vázquez, MD María del Carmen Lobón-Agúndez, MD Francisco Javier Palau-Cuevas, MD Paloma Henares-García, MD Fernando Gavilán-Martínez, MD Sandra Fernández-Plaza, MD, PbD Carmelo Prieto-Zancudo, MD

Conflicts of interest: authors report none.

CORRESPONDING AUTHOR

Antonio Calvo-Cebrián Centro de Salud Galapagar Avda Víctimas del Terrorismo 3 28260 Galapagar, Madrid, Spain acalvo@salud.madrid.org

ABSTRACT

PURPOSE We investigated whether lung ultrasound (US) performed in primary care is useful and feasible for diagnosing community-acquired pneumonia (CAP) compared with chest radiography, as most previous research has been conducted in hospital settings.

METHODS We undertook a prospective observational cohort study of lung US performed in 12 primary care centers. Patients aged 5 years and older with symptoms suggesting CAP were examined with lung US (by 21 family physicians and 7 primary care pediatricians) and chest radiograph on the same day. We compared lung US findings with the radiologist's chest radiograph report as the reference standard, given that the latter is the most common imaging test performed for suspected CAP in primary care. The physicians had varied previous US experience, but all received a 5-hour lung US training program.

RESULTS The study included 82 patients. Compared with chest radiography, positive lung US findings (consolidation measuring >1 cm or a focal/asymmetrical B-lines pattern) showed a sensitivity of 87.8%, a specificity of 58.5%, a positive likelihood-ratio of 2.12, and a negative likelihood-ratio of 0.21. Findings were similar regardless of the physicians' previous US training or experience. We propose a practical algorithm whereby patients having consolidation measuring greater than 1 cm or normal findings on lung US could skip chest radiography, whereas patients with a B-lines pattern without consolidation (given its low specificity) would need chest radiography to ensure appropriate management. Lung US was generally performed in 10 minutes or less.

CONCLUSION Point-of-care lung US in primary care could be useful for investigating suspected CAP (avoiding chest radiography in most cases) and is likely feasible in daily practice, as short training programs appear sufficient and little time is needed to perform the scan.

Ann Fam Med 2022;20:227-236. https://doi.org/10.1370/afm.2796

INTRODUCTION

ommunity-acquired pneumonia (CAP) is defined as a pulmonary infection developing in individuals who have not had recent contact with the health system.¹ The main causative pathogens are *Streptococcus pneumoniae*, *Hemophilus influenzae*, *Stapbylococcus aureus*, influenza viruses, and other respiratory viruses.

Affected adults may have general malaise, fever, cough, chills, expectoration, respiratory distress, tachycardia, tachypnea, and abnormal auscultation.¹ Frequently, elderly patients do not show many classic symptoms. Radiographic confirmation is not always necessary to establish the diagnosis in outpatient settings,² but some guidelines recommend performing chest radiography, even though this imaging is not perfectly sensitive or specific.³

The etiology of CAP in childhood depends on age. In patients younger than 5 years, viruses predominate (and other respiratory diseases, such as bronchiolitis or recurrent wheezing, are frequent and difficult to differentiate); in patients aged 5 years and older, the etiology is more similar to that in adults.⁴ Pediatric guidelines outline CAP diagnosis based on clinical suspicion, allowing treatment without chest radiography in mild cases (avoiding exposure to ionizing radiation).^{5,6} Unfortunately, without a unique clinical definition of pneumonia that can reliably differentiate CAP from other respiratory diseases,⁷ forgoing imaging may increase overdiagnosis and antibiotic overuse.⁸ This situation could explain why chest radiography is still frequently used in nonserious cases.⁹ Use of lung ultrasound (US)

ANNALS OF FAMILY MEDICINE * WWW.ANNFAMMED.ORG * VOL. 20, NO. 3 * MAY/JUNE 2022



could retain the benefits of imaging while avoiding patients' exposure to ionizing radiation.

Several previous studies and meta-analyses support the role of lung US as a useful tool for CAP diagnosis with even higher sensitivity and specificity than chest radiography when compared with computed tomography (CT),¹⁰⁻¹⁶ but almost all were performed in hospital settings. To our knowledge, in primary care, where most patients are less severely ill, the only published studies have focused on COVID-19, have been opinions or research projects (without results), or have been limited to children in poor-resource settings.¹⁷⁻²¹ It seems neither lengthy training nor lengthy experience is required to perform lung US in patients with suspected CAP, with most studies showing adequate interobserver agreement between experts and inexperienced professionals,^{16,20} although a recent meta-analysis concluded that there were differences between novice and advanced sonographers for pediatric patients.²² Despite current evidence supporting the use of lung US for CAP diagnosis, the scarcity of evidence in primary care indicates a need for new studies.

The main aim of this study was therefore to assess the diagnostic utility of lung US performed by primary care physicians in patients aged 5 years and older with suspected CAP, compared with chest radiography. Secondary objectives were to propose an algorithm to guide decision making in clinical practice; to explore differences in results by patient age-group (pediatric vs adult) and by levels of physicians' prior training and prior experience with US; and to assess time spent on each scan to determine its feasibility in primary care.

METHODS

Between July 2019 and February 2020, patients with clinically suspected CAP were recruited using nonprobability consecutive sampling by 28 physicians (21 family physicians, 7 primary care pediatricians) from 12 primary care centers having US devices in Madrid, Spain. Inclusion and exclusion criteria are detailed in Table 1. The study was approved by the Clinical Research Ethics Committee of Puerta de Hierro Majadahonda University Hospital (reference number 03.19) and the Primary Care Northwest Research Ethics Committee of Madrid region (reference number 07-2018). All patients (or their parents in the case of children) gave written informed consent for use of their personal and clinical data for research purposes.

The flow of patients is outlined in Figure 1. Each patient had a clinical evaluation (history, physical examination, and peripheral oxygen saturation [SpO₂] measurement) and, if the primary care physician suspected CAP (and inclusion and exclusion criteria were met), the patient was invited to participate and included in the study after providing informed consent. Immediately thereafter, the same physician performed a lung US scan without assistants. Despite varied previous US training and experience, all physicians had to have previously completed the 40-hour Madrid Health System's basic abdominal US training (to ensure fundamental knowledge about the modality), and all completed a dedicated 5-hour theoretical and practical lung US training just before beginning the study.

Several US devices were used: the MyLabSix (Esaote Group; used by 12 physicians in 35 patients); the MyLab 40 (Esaote Group; 6 physicians, 15 patients); the DC-N3

Table 1. Inclusion and Exclusion Criteria

Inclusion criteria^a

Aged 5 years or older with clinically suspected CAP and either of the following features:

Fever^b characterized by 1 of following:

>72 hours of fever and cough without any improvement Fever >72 hours with purulent sputum

Fever with ≥ 1 of following: pleuritic pain; focal or asymmetric auscultation of crackles or hypoventilation; dyspnea (subjective); signs of breathing distress such as tachypnea, retractions, or nasal flaring (objective); SpO₂ <95%; hemoptysis

Isolated fever without focus lasting >4 days

Reappearance or worsening of fever after clinical improvement of a respiratory condition

No fever, but presence of 1 of following:

Cough and purulent sputum lasting >4 days

Cough with \geq 1 of following: pleuritic pain; focal or asymmetric auscultation of crackles or hypoventilation; dyspnea (subjective); signs of breathing distress such tachypnea, retractions, or nasal flaring (objective); SpO₂ <95%

- Cough lasting >4 weeks, even as an isolated symptom
- Dyspnea in patients aged >75 years

Exclusion criteria

Hospital admission within past 30 days (ie, possible nosocomial pneumonia instead of CAP)

Pneumonia already diagnosed during current illness by an imaging test

Receipt of antibiotics for current illness

Previous diagnosis of chronic obstructive pulmonary disease

- Previous diagnosis of asthma, or suspicion of asthma attack or bronchial spasm in current illness
- Children with previous diagnosis of recurrent wheezing related to viral infections in whom current illness suggests same diagnosis

Lung or pleural cancer

Previous pleurodesis

Previous thoracic surgery

Other chronic lung diseases (eg, pulmonary fibrosis)

Terminal disease (life expectancy <6 months)

Hemodynamic instability

Declined lung ultrasound and/or chest radiograph

Inability to go to the hospital for chest radiograph the same day Declined to sign informed consent

CAP = community-acquired pneumonia; SpO₂ = peripheral oxygen saturation.

^a Inclusion criteria were selected to avoid inclusion solely for *clinical suspicion of pneumonia*, a term that has greater potential subjectivity in its interpretation.

^b Temperature ≥38°C not explained by extrathoracic symptoms.

 $^{\rm c}$ Exclusion criteria were primarily selected to avoid clinical conditions that might confound lung ultrasound findings.

ANNALS OF FAMILY MEDICINE + WWW.ANNFAMMED.ORG + VOL. 20, NO. 3 + MAY/JUNE 2022

(Mindray Medical International Limited; 4 physicians, 12 patients); the Logiq F6 (General Electric; 4 physicians, 9 patients); the Logiq C5 Premium (General Electric; 1 physician, 7 patients); and the MicroMaxx (Sonosite Inc; 1 physician, 4 patients). No handheld devices were used.

For the lung US, with the patient preferably seated, the physician fully scanned the entire area of both hemithoraces (including all intercostal spaces of the posterior, lateral, and anterior areas), rather than just obtaining several static views. Convex probes (3-7 MHz, primarily for adults) and linear probes (8-14 MHz, primarily for children) were used. Immediately after lung US, each patient went to the referral hospital for a chest radiograph (not available at most primary care centers in our setting), which was later read by a radiologist from that hospital. The radiologist's report was considered the reference standard for comparison. No blood tests were performed before the imaging tests. Treatment and follow-up data were not considered, as the aim was to compare diagnosis between the 2 imaging modalities. All data were recorded anonymously.

The result of lung US (the index test) was the primary analyzed variable. With the clinical suspicion of CAP, lung US was considered positive if any of the following were present: 1 or more consolidations (defined as subpleural hypoechogenic areas with an echogenic air bronchogram) greater than 1 cm in diameter, or a focal, unilateral, or asymmetrical bilateral B-lines pattern (including coalescent B-lines) (Figure 2).²³ It was considered negative when it showed a bilateral A-lines pattern.

Chest radiograph (the reference test) was considered positive if the conclusion of the radiologist's report stated a finding of any alveolar consolidation or interstitial pneumonia. It was considered negative if the report indicated normal findings or peribronchial thickening without evident infiltrates.

Secondary variables were patients' clinical data, physicians' previous accredited training in and experience using US, and time spent performing each lung US scan.

We performed statistical analysis using the χ^2 test for categorical variables (if expected frequencies were low, we

> applied the Yates correction or likelihood ratio test, accepting the most conservative result); the Student *t* test for continuous variables (when normal distribution was shown by the Kolmogorov-Smirnov-Lilliefors test); and the Mann-Whitney U test or Spearman ρ test (for other distributions). The significance level was less than .05. We calculated sensitivity, specificity, predictive values, and positive and negative likelihood ratios of lung US, as well as their 95% confidence intervals. All analyses were prespecified and performed with SPSS version 24.0 software (IBM Corp).

RESULTS

Characteristics of the study's 82 patients and 28 primary care physicians are detailed in Table 2. The patients had a median age of 47 years; the majority had a fever (70.7%), cough (97.6%), expectoration (70.7%), and crackles on auscultation (59.8%). Their median SpO₂ was 97%. The physicians were predominantly family physicians (75%); they had a median of 85 hours of previous accredited US training and 4.5 years of previous US experience.

On lung US, 25 patients (30.5%) had at least 1 consolidation exceeding 1 cm; 28 patients (34.1%) had a B-lines pattern without consolidations; and 29 patients (35.4%) had a negative result (Table 3). Chest radiograph findings were positive in 41 patients (50%).

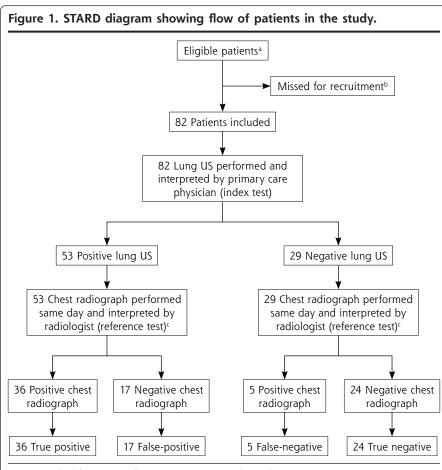

STARD = Standards for Reporting of Diagnostic Accuracy; US = ultrasound.

^a Defined by the study's inclusion and exclusion criteria (Table 1). All had a history and physical examination performed by the primary care physician.

^b Study protocol did not require recording of number of potentially eligible patients who were missed (due to patient declining to participate or insufficient time to explain the study).

^c All chest radiographs were performed the same day at the referral hospital. For this study, the chest radiograph result used for analyses was the one in the report from the hospital's radiology department (interpretation of the radiograph by the primary care physician was not included).

ANNALS OF FAMILY MEDICINE + WWW.ANNFAMMED.ORG + VOL. 20, NO. 3 + MAY/JUNE 2022

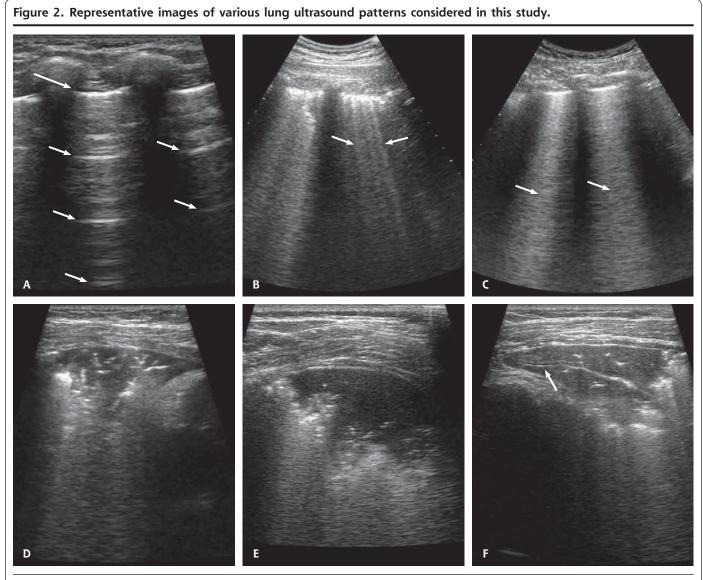

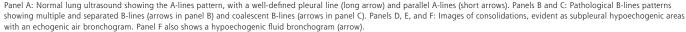

The lung US and chest radiograph results were significantly associated (P < .001). In the full cohort, lung US showed sensitivity of 87.8% (95% CI, 74.5%-94.7%), specificity of 58.5% (95% CI, 43.4%-72.2%), a positive predictive value of 67.9% (95% CI, 54.5%-78.9%), a negative predictive value of 82.8% (95% CI, 65.5%-92.4%), a positive likelihood ratio of 2.12 (95% CI, 1.45-3.10), and a negative likelihood ratio of 0.21 (95% CI, 0.09-0.49) (Table 4).

Figures 3A and 3B show concordance of the imaging modalities in each patient with lung US performed by family physicians and by pediatricians, respectively. Nearly one-half of the false results in the former occurred among only 2 family physicians who had some of the most US training and experience, possibly biasing results in these physician subgroups (Table 2). Most of those false results were false-positives, which may have been due to the greater sensitivity of lung US (ie, they could actually have been falsenegatives on chest radiography). The few false-negatives had only subtle consolidations on chest radiography.

If lung US had been considered positive with a consolidation only, without any B-lines pattern, specificity would have increased to 82.9% (95% Cl, 68.7%-91.5%), but sensitivity would have decreased to 43.9% (95% Cl, 29.9%-59.0%); the positive predictive value would have increased slightly to 72.0% (95% Cl, 52.4%-85.7%), while the negative predictive value would have decreased more greatly to 59.6% (95% Cl, 46.7%-71.4%), with a positive likelihood ratio of 2.57 (95% Cl, 1.21-5.49) and a negative likelihood ratio of 0.68 (95% Cl, 0.50-0.92). On the other hand, among the 28 patients with a B-lines pattern without any consolidations on lung US, the chest radiograph showed alveolar consolidation in 15 (53.6%) and interstitial pneumonia in 3 (10.7%), and was negative in 10 (35.7%).

These results guided us to propose an algorithm for applying lung US results in clinical practice (Figure 4). According to this algorithm, a normal result would allow conservative management, although clinical follow-up would be needed. Consolidation would allow antibiotic prescribing without chest radiography because of the higher specificity of this finding. Finally, a focal or asymmetrical B-lines pattern without any consolidations would require chest radiography, which would either avoid unnecessary treatment (if negative) or alter treatment choice (if showing interstitial pneumonia).

Subgroup analyses based on patients' age group (pediatric vs adult), physicians' previous US training, and physicians' previous US experience generally produced similar results

| Characteristic | Value | |
|---|----------------|--|
| Patients | | |
| Sex, female, No. (%) | 42 (51.2) | |
| Age, median (IQR), γ | 47 (22-60) | |
| Age by age-group ^a | | |
| Pediatric, mean (SD), y | 8.9 (2.3) | |
| Adult, mean (SD), y | 51.3 (16.8) | |
| Temperature ≥38°C, No. (%) | 58 (70.7) | |
| Signs and symptoms, No. (%) | | |
| Cough | 80 (97.6) | |
| Expectoration | 58 (70.7) | |
| Hemoptysis | 3 (3.7) | |
| Pleuritic pain | 22 (26.8) | |
| Dyspnea (subjective) | 27 (32.9) | |
| Signs of respiratory distress | 9 (11.0) | |
| Auscultatory findings, No. (%) ^b | | |
| Normal | 16 (19.5) | |
| Crackles | 49 (59.8) | |
| Hypoventilation | 16 (19.5) | |
| Rhonchi | 7 (8.5) | |
| Wheezing | 6 (7.3) | |
| SpO ₂ , median (IQR), % | 97 (95-98) | |
| Primary care physicians | | |
| Specialty, No. (%) | | |
| Family physician | 21 (75) | |
| Pediatrician | 7 (25) | |
| Previous accredited US training, median (IQR), h | 85 (49-244) | |
| Previous US experience, median (IQR), y | 4.5 (2-6.75) | |
| Number of patients recruited per physician, median (IQR) [range] | 2 (1-3.8) [1-8 | |

 $IQR = interquartile \ range; \ SpO_2 = peripheral \ oxygen \ saturation; \ US = ultrasound.$

^a There were 15 patients in the pediatric age-group (aged 5-14 years) and 67 patients in the adult age-group (aged \geq 14 years). ^b More than 1 finding possible. (Table 4). Lung US appeared to perform somewhat better in pediatric patients (Table 4, Figure 3B), although this finding may have been influenced by the small size of this subgroup.

The time spent performing the lung US scan was 10 minutes or less in 85.4% of patients (median = 10 minutes; interquartile range, 7-10 minutes; range, 3-20 minutes) (Table 3). Scanning time was not significantly associated with patients' age or physicians' previous US training or experience.

DISCUSSION

Evidence of the usefulness of lung US in primary care for CAP diagnosis is still lacking, as almost all previous studies were conducted in hospital settings (emergency departments or intensive care units). In primary care, most patients' symptoms are not severe enough to warrant a hospital visit, so the clinical scenario differs. Our research tries to provide evidence in this regard.

Several previous studies compared lung US with a CT scan as the gold standard, or with combined results of a CT scan and chest radiograph,^{13-15,24,25} although a few compared lung US with the radiologist's report on chest radiograph.^{26,27} We chose the latter option (while bearing in mind that the chest radiograph is not a perfect reference standard) as patients' symptoms were generally mild or moderate, the study was conducted in primary care, and chest radiography is the imaging test performed in usual practice.

In patients with suspected pneumonia, previous studies sufficiently demonstrated that the presence of a consolidation measuring greater than 1 cm on lung US is quite specific for consolidation found on chest radiography,^{10,11,16,20,24,28-30} and our results agree. Most studies (largely performed with patients likely to be sicker) did not consider the B-lines

| Imaging Test and Result | Patients, No. (%) |
|--|-------------------|
| Lung US ^a | |
| Negative (A-lines pattern) | 29 (35.4) |
| Positive | 53 (64.6) |
| \geq 1 consolidation measuring >1 cm ^b | 25 (30.5) |
| B-lines pattern without any consoli- dation measuring >1 cm | 28 (34.1) |
| Chest radiography | |
| Negative | 41 (50.0) |
| Normal | 36 (43.9) |
| Peribronchial thickening | 5 (6.1) |
| Positive | 41 (50.0) |
| Alveolar consolidation | 35 (42.7) |
| Interstitial pneumonia | 4 (4.9) |
| Both alveolar and interstitial findings | 2 (2.4) |

^b Mean (SD) consolidation depth diameter was 2.73 cm (0.86 cm).

ANNALS OF FAMILY MEDICINE + WWW.ANNFAMMED.ORG + VOL. 20, NO. 3 + MAY/JUNE 2022

pattern to be a positive lung US finding in the context of clinically suspected pneumonia. In our experience in primary care, however, we noticed that many patients with nonsevere symptoms having a B-lines pattern on lung US had alveolar consolidations on their chest radiograph. International recommendations²³ have noted that when pneumonia is clinically suspected, a focal or asymmetric B-lines pattern could indicate its presence, given that consolidations still small in size (as occur in the first stages of CAP) and not directly

contacting the pleura could produce just a B-lines pattern if there is only perilesional edema contacting the pleura.^{31,32} We aimed to investigate this possibility and therefore considered presence of a B-lines pattern to be a positive lung US result.

Our findings show good sensitivity of lung US, comparable to that in previous studies.^{12-15,20,26-28,33,34} Conversely, the lower specificity we observed could be at least partly explained by the proven higher sensitivity of lung US relative to chest radiography, when compared with CT scan.^{16,35-37}

| Table 4. Diagnostic Performance of Lung US Compared With Chest Radiography, in Full Cohort and in Subgroups | | | | | | | |
|---|--------------------------|----------------------|-------------------|----------------------------|---|--|--|
| | Chest Radiography Result | | | | | | |
| Lung US Result | Positive, No. (%) | Negative, No. (%) | Total, No. (%) | OR (95% CI) [P Value] | Diagnostic Performance of Lung US, Value (95% CI) | | |
| Full cohort | | | | | | | |
| Positive lung US | 36 (87.8) | 17 (41.5) | 53 (64.6) | 10.2 (3.3-31.2) [<.001] | Sensitivity: 0.88 (0.75-0.95); specificity: 0.59 (0.43-0.72); PPV: 0.68 (0.55-0.79); NPV: 0.83 (0.66-0.92); positive LR | | |
| Negative lung US | 5 (12.2) | 24 (58.5) | 29 (35.4) | | | | |
| Total | 41 (100) | 41 (100) | 82 (100) | | 2.12 (1.45-3.10); negative LR: 0.21 (0.09-0.49) | | |
| Patients' age group | | | | | | | |
| Pediatric | | | | | | | |
| Positive lung US | 8 (100) | 1 (14.3) | 9 (60.0) | 96ª (2.7-3,362) | Sensitivity: 1 (0.68-1); specificity: 0.86 (0.49-0.97); PPV: 0.89 (0.57-0.98); NPV: 1 (0.61-1); positive LR: 6.99 (1.14 42.97); negative LR: not calculable | | |
| Negative lung US | 0 (0) | 6 (85.7) | 6 (40.0) | [.001] | | | |
| Total | 8 (100) | 7 (100) | 15 (100) | | | | |
| Adult | () | () | - (/ | | | | |
| Positive lung US | 28 (84.8) | 16 (47.1) | 44 (65.7) | 6.3 (2.0-20.2) | Sensitivity: 0.85 (0.69-0.93); specificity: 0.53 (0.37-0.69); PPV: 0.64 (0.49-0.76); NPV: 0.78 (0.58-0.90); positive L | | |
| Negative lung US | 5 (15.2) | 18 (52.9) | 23 (34.3) | [.001] | | | |
| Total | 33 (100) | 34 (100) | 67 (100) | | 1.80 (1.23-2.65); negative LR: 0.29 (0.12-0.68) | | |
| Physicians' accredited | | | . , | | | | |
| <100 hours | u us training | y une | | | | | |
| Positive lung US | 18 (90.0) | 6 (35.3) | 24 (64.9) | 16.5 (2.8-96.7) | Sensitivity: 0.90 (0.70-0.97); specificity: 0.65 (0.41-0.83); | | |
| Negative lung US | 2 (10.0) | 11 (64.7) | 13 (35.1) | [.001] | PPV: 0.75 (0.55-0.88); NPV: 0.85 (0.58-0.96); positive LF | | |
| Total | 20 (10.0) | 17 (100) | 37 (100) | [.001] | 2.55 (1.32-4.93); negative LR: 0.16 (0.04-0.60) | | |
| ≥100 hours | 20 (100) | 17 (100) | 57 (100) | | | | |
| Positive lung US | 18 (85.7) | 11 (45.8) | 29 (64.4) | 7.1 (1.6-30.6) | Sensitivity: 0.86 (0.65-0.95); specificity: 0.54 (0.35-0.72); | | |
| Negative lung US | 3 (14.3) | 13 (54.2) | 16 (35.6) | [.005] | PPV: 0.32 (0.44-0.77); NPV: 0.81 (0.57-0.93); positive LR | | |
| Total | 21 (100) | 24 (100) | 45 (100) | [.005] | 1.87 (1.17-2.99); negative LR: 0.26 (0.09-0.80) | | |
| | | | 15 (100) | | | | |
| Physicians' experience | te using US | | | | | | |
| <3 years Positive lung US | 7 (100) | 2 (27 5) | 10 (66 7) | 22 28 (1 0 576 1) | Sensitivity: 1 (0.65-1); specificity: 0.63 (0.31-0.86); PPV: | | |
| Negative lung US | | 3 (37.5) | 10 (66.7) | 23.3ª (1.0-576.1) [.03] | 0.70 (0.40-0.89); NPV: 1 (0.57-1); positive LR: 2.67 (1.09- | | |
| | 0 (0) | 5 (62.5) | 5 (33.3) | [.05] | 6.52); negative LR: not calculable | | |
| Total | 7 (100) | 8 (100) | 15 (100) | | | | |
| 3-6 years | יר בסי מב | | | 0(10417) | $Constitution = 0.02 (0.64, 0.02), = \frac{16}{16} + 0.064 (0.20, 0.04)$ | | |
| Positive lung US | 20 (83.3) | 5 (35.7) | 25 (65.8) | 9 (1.9-41.7) | Sensitivity: 0.83 (0.64-0.93); specificity: 0.64 (0.39-0.84); PPV: 0.80 (0.61-0.91); NPV: 0.69 (0.42-0.87); positive LR: | | |
| Negative lung US | 4 (16.7) | 9 (64.3) | 13 (34.2) | [.005] | 2.33 (1.13-4.82); negative LR: 0.26 (0.10-0.69) | | |
| Total | 24 (100) | 14 (100) | 38 (100) | | | | |
| >6 years | 0 (00) | 0 (47 4) | 10 (62.1) | 10 (1 1 05 3) | | | |
| Positive lung US | 9 (90) | 9 (47.4) | 18 (62.1) | 10 (1.1-95.2) | Sensitivity: 0.90 (0.60-0.98); specificity: 0.53 (0.32-0.73); PPV: 0.50 (0.29-0.71); NPV: 0.91 (0.62-0.98); positive LR: | | |
| Negative lung US | 1 (10) | 10 (52.6) | 11 (37.9) | [.04] | 1.90 (1.13-3.19); negative LR: 0.19 (0.02-0.98); positive LR | | |
| Total | 10 (100) | 19 (100) | 29 (100) | | | | |

LR = likelihood ratio; NPV = negative predictive value; OR = odds ratio; PPV = positive predictive value; US = ultrasoun

^a In the 2 cases where a cell contained a 0 value, the OR was calculated by imputing 0.5 for that cell.

ANNALS OF FAMILY MEDICINE + WWW.ANNFAMMED.ORG + VOL. 20, NO. 3 + MAY/JUNE 2022

Several lung US false-positives thus could actually have been chest radiograph false-negatives, especially if a consolidation measuring greater than 1 cm was found on lung US.^{28,33,38} The specificity found in this study is consistent with that in previous studies having a similar design.^{25-27,33} Nevertheless, our results support certain practices outlined in our proposed algorithm: (1) the higher specificity of consolidation measuring greater than 1 cm on lung US would allow primary care physicians to directly prescribe antibiotics without performing chest radiography, and (2) normal lung US would initially allow physicians to rule out pneumonia, avoiding chest radiography and antibiotic prescription, although subsequent follow-up would be recommended to detect worsening in the few patients possibly having false-negative lung US results. Lung US also allows serial imaging controls if needed.

Among the patients with a B-lines pattern without consolidation on lung US, more than 50% were indeed found to have alveolar consolidation on chest radiography. This finding, consistent with that in other studies,³⁰ supports the potential relevance of B-lines patterns in this population; however, 10.7% had interstitial pneumonia and 35.7% had a normal chest radiograph—clinical situations that need distinctly different management. We therefore propose in our algorithm that a finding of only a B-lines pattern without consolidations should be followed by a chest radiograph to refine treatment and follow-up.

Despite the small number of pediatric patients recruited, lung US sensitivity and specificity in the age group 5 to 14 years were especially good. This finding agrees with that of previous meta-analyses.^{10-12,39,40} It suggests that radiation-free lung US could be particularly useful in the pediatric population, reducing antibiotic prescriptions in primary care when compared with the approach of treating solely based on clinical suspicion of CAP.^{5,6} In our study sample, our proposed algorithm would have correctly avoided 40% of pediatric antibiotic prescriptions.

Time spent on procedures is very relevant in primary care. It would not be efficient or ethical to propose lengthy tests when physicians could better use the time for other important clinical tasks. Here, the large majority of lung US scans took

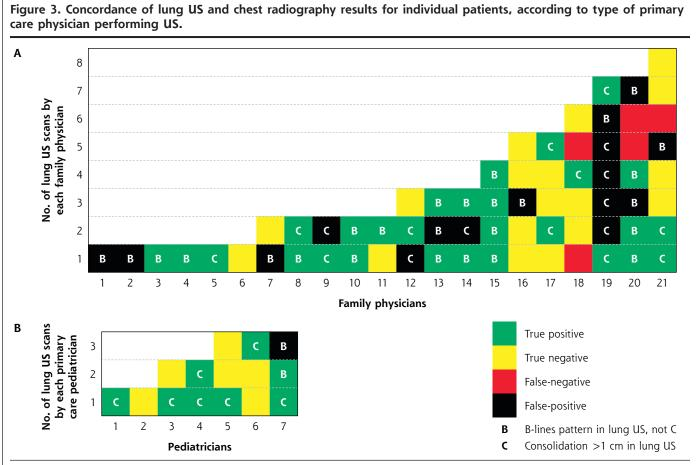

US = ultrasound.

Notes: Figure shows result of lung US performed by primary care physicians (index test) compared with result of chest radiograph as interpreted by a radiologist (reference test). Each block represents a lung US scan and is color coded to show the test result. Blocks are arranged vertically in chronological order, with the first scan at the bottom. Panel A: Adult patients (aged >14 years) with lung US performed by family physicians. Almost one-half of all false results were accounted for by physicians 19 and 20, who had among the most US training and experience. Panel B: Pediatric patients (aged 5-14 years) with lung US performed by primary care provide the adjust primary care pediatricians. Note that despite the initial clinical suspicion of pneumonia, patients with true-negative results (40% of pediatric results) would not have received antibiotics according to the algorithm shown in Figure 4.



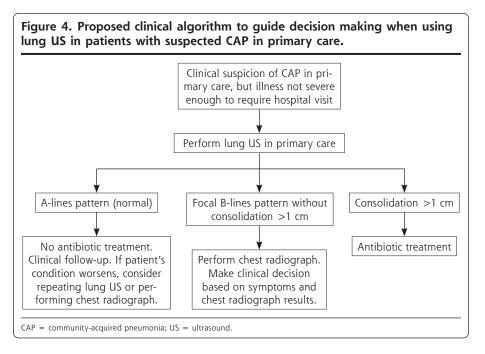

10 minutes or less, which could be an efficient use of time in routine clinical practice. A meta-analysis found that lung US scanning required less than 13 minutes.²⁹

Although the different levels of previous training in and experience with US among participating physicians could be considered a study limitation, we found similar results between subgroups. None of the physicians were absolutely new to US use, but we conducted a training session in lung US taking just 5 hours. Our results suggest that this training was enough for most of the inexperienced primary care physicians to acquire sufficient competency. There is no consensus on the level of training needed to perform lung US for CAP diagnosis, and there are several different lung US training models⁴¹; therefore, results may differ in settings other than primary care. Our findings suggest that implementing a short lung US training for primary care physicians could be useful. A recent study performed in a poor-resource setting had a similar conclusion.⁴²

Strengths and Limitations

This is, to our knowledge, the first study performed specifically in primary care in a high-resource setting to analyze feasibility and utility of lung US in patients with suspected CAP. Participation of physicians from multiple health centers allowed us to better analyze real conditions of clinical practice, showing positive results after short training even among physicians with little prior experience. The results let us propose a practical algorithm to guide decision making, which will need to be prospectively tested to ensure its usefulness.

The small sample size is a study limitation. We planned to continue patient recruitment longer, but the COVID-19 pandemic interrupted it abruptly, sooner than expected. Nevertheless, the study's results are significant even with this

sample size, although larger samples would have probably reduced confidence intervals and clarified potential differences in subgroup analyses. As previously mentioned, chest radiograph is not a perfect reference, as lung US could be even more sensitive. We chose it because it is the most commonly performed imaging test in this clinical scenario, and the large majority of patients had mild or moderate illness (so performing a CT scan would have been unethical because of its radiation). Comparison with an expert sonographer, which could have been a good reference and would have allowed us to assess interobserver accuracy in lung US, was not possible because of logistic issues related to the small size and dispersion of the participating centers. Although each chest radiograph was evaluated by only 1 radiologist, several radiologists from

different hospitals participated, which could decrease potential bias. We did not consider clinical follow-up to establish final diagnosis or illness severity because our purpose was to analyze whether lung US imaging was comparable to chest radiography in the described clinical scenario. Further randomized trials analyzing outcomes such as clinical evolution or antibiotic prescription by imaging modality are needed. Exclusion of patients with respiratory diseases (and children younger than 5 years) could also be considered a limitation, as many of those patients could have a higher probability of experiencing CAP. Considering the scarce evidence in primary care, however, we preferred to conduct this initial study in a population without a high possibility of confounding lung US findings that could have been misinterpreted as CAP. Further studies in the excluded populations are needed and will be the focus of our group's next research. In our primary care setting, consultations and diagnostic tests are free of charge for patients, and availability of US devices in each center is common; our conclusions about feasibility could differ in other primary care settings.

Conclusion

Point-of-care lung US in primary care for patients with nonsevere symptoms having suspected CAP seems to be useful and feasible, and our results let us propose an algorithm to guide decision making. This approach could possibly avoid radiation exposure (and unnecessary referrals if chest radiography is not available in the primary care clinic, as is usually the case in our setting) if lung US is normal or a consolidation greater than 1 cm in diameter is found (2 situations that accounted for approximately two-thirds of our patients). Furthermore, it can improve the diagnostic capacity of primary care physicians at the point of care, and allows serial imaging

controls should patients' clinical condition worsen. A focal or asymmetrical B-lines pattern could indicate CAP if it is clinically suspected, but it should probably be followed by a chest radiograph to better inform clinical decisions; future research in patients with nonsevere symptoms should consider the B-lines pattern as a potential indicator of early or mild CAP. Lung US for suspected CAP does not seem to require lengthy training or extensive experience, and the technique usually can be performed in 10 minutes or less. Although we compared lung US with chest radiography (which could be considered a suboptimal reference), and larger and longer studies are needed to reproduce the findings, our study suggests that implementing training programs and using lung US for suspected CAP could be useful and feasible for family physicians and pediatricians working at primary care.

Read or post commentaries in response to this article.

Key words: ultrasonography; thoracic radiography; pneumonia; diagnosis; primary health care; lung; sensitivity and specificity; point of care systems; practicebased research

Submitted April 19, 2021; submitted, revised, August 25, 2021; accepted November 11, 2021.

Author affiliations: Galapagar Primary Care Center, Madrid, Spain (F.J.R-C., A.C., J.D., P.H., S.F., C.P.); Ultrasound Working Group of the Spanish Association of Primary Care Paediatrics (AEPap), Madrid, Spain (F.J.R-C., J.D.); Ultrasound Working Group of the Madrid Society of Family and Community Medicine (SoMaMFyC), Madrid, Spain (A.C.); Ultrasound Working Group of the Spanish Society of Family and Community Medicine (semFYC), Barcelona, Spain (A.C.); Monterrozas Primary Care Center, Madrid, Spain (M.C.); San Juan de la Cruz Primary Care Center, Madrid, Spain (F.L.); Universidad Francisco de Vitoria, Madrid, Spain (F.L.); Aravaca Primary Care Center, Madrid, Spain (M.D.C.L); San Carlos Primary Care Center, Madrid, Spain (F.J.P); Palma Norte Primary Care Center, Madrid, Spain (F.G.).

Acknowledgments: We are very grateful to all the investigators who actively collaborated with this research: Dr Pilar Soladana-Blanco (family physician, Centro de Salud Galapagar); Dr Juan Antonio García-Sánchez (primary care pediatrician, Centro de Salud San Carlos, San Lorenzo de El Escorial); Dr Marta Imaz-Rubalcaba (family physician, Centro de Salud Torrelodones); Mª Teresa Gijón-Conde (family physician, Centro de Salud Cerro del Aire, Majadahonda); Dr Nieves Marina Puente-García (family physician, Centro de Salud Galapagar); Dr Pilar García-Guzmán (primary care pediatrician, Centro de Salud San Juan de la Cruz, Pozuelo); Dr María del Carmen Antón-Sanz (family physician, Centro de Salud Collado Villalba Estación); Dr Nuria González-Alonso (family physician, Centro de Salud Collado Villalba Estación); Dr Olga Vicente-López (family physician, Centro de Salud La Marazuela, Las Rozas); Dr Silvia Membrado-Gómez (family physician, Centro de Salud Galapagar); Dr Ana María Carrasco-Torres (primary care pediatrician, Centro de Salud Galapagar); Dr María Luisa Sanz-Calvo (primary care pediatrician, Centro de Salud Palma Norte); Dr Cristina Ciria-de Pablo (family physician, Centro de Salud Torrelodones); Dr Alexandra Bonevic-Miletic (family physician, Centro de Salud Collado Villalba Estación); Dr Lourdes del Río-Martín (family physician, Centro de Salud Isla de Oza); Dr Esther Minguela (family physician, Centro de Salud Valle de la Oliva, Majadahonda); Dr María Teresa González-Cantueso (family physician, Centro de Salud Collado Villalba Estación). Thanks to Luisa María Cabello-Ballesteros for her contribution in the design of the study and to Carmen Ruiz-Tuñón for her help in organizing the initial US training for the primary care physicians. And thanks to Victor Gillanders for his kind revision of the English version of the manuscript.

References

1. Musher DM, Thorner AR. Community-acquired pneumonia. N Engl J Med. 2014;371(17):1619-1628. 10.1056/NEJMra1312885

- Metlay JP, Waterer GW, Long AC, et al. Diagnosis and treatment of adults with community-acquired pneumonia. An official clinical practice guideline of the American Thoracic Society and Infectious Diseases Society of America. *Am J Respir Crit Care Med.* 2019;200(7):e45-e67. <u>10.1164/rccm.201908-1581ST</u>
- 3. Woodhead M, Blasi F, Ewig S, et al; Joint Taskforce of the European Respiratory Society and European Society for Clinical Microbiology and Infectious Diseases. Guidelines for the management of adult lower respiratory tract infections—full version. *Clin Microbiol Infect.* 2011;17(Suppl 6):E1-E59. 10.1111/j.1469-0691.2011.03672.x
- Barson WJ. Pneumonia in children: epidemiology, pathogenesis, and etiology. UpToDate. Accessed Dec 16, 2020. <u>https://www.uptodate.com/contents/</u> pneumonia-in-children-epidemiology-pathogenesis-and-etiology
- Harris M, Clark J, Coote N, et al; British Thoracic Society Standards of Care Committee. British Thoracic Society guidelines for the management of community acquired pneumonia in children: update 2011. *Thorax*. 2011;66 (Suppl 2):ii1-ii23. 10.1136/thoraxjnl-2011-200598
- Bradley JS, Byington CL, Shah SS, et al; Pediatric Infectious Diseases Society and the Infectious Diseases Society of America. The management of community-acquired pneumonia in infants and children older than 3 months of age: clinical practice guidelines by the Pediatric Infectious Diseases Society and the Infectious Diseases Society of America. *Clin Infect Dis.* 2011;53(7): e25-e76. 10.1093/cid/cir531
- Shah SN, Bachur RG, Simel DL, Neuman MI. Does this child have pneumonia? The rational clinical examination systematic review. JAMA. 2017;318(5): 462-471. 10.1001/jama.2017.9039
- Zimmerman DR, Kovalski N, Fields S, Lumelsky D, Miron D. Diagnosis of childhood pneumonia: clinical assessment without radiological confirmation may lead to overtreatment. *Pediatr Emerg Care*. 2012;28(7):646-649. 10.1097/PEC.0b013e31825cfd53
- Bowen SJM, Thomson AH. British Thoracic Society Paediatric Pneumonia Audit: a review of 3 years of data. *Thorax*. 2013;68(7):682-683. <u>10.1136/</u> thoraxjnl-2012-203026
- Pereda MA, Chavez MA, Hooper-Miele CC, et al. Lung ultrasound for the diagnosis of pneumonia in children: a meta-analysis. *Pediatrics*. 2015;135(4): 714-722. 10.1542/peds.2014-2833
- Balk DS, Lee C, Schafer J, et al. Lung ultrasound compared to chest x-ray for diagnosis of pediatric pneumonia: a meta-analysis. *Pediatr Pulmonol.* 2018; 53(8):1130-1139. 10.1002/ppul.24020
- Najgrodzka P, Buda N, Zamojska A, Marciniewicz E, Lewandowicz-Uszyńska A. Lung ultrasonography in the diagnosis of pneumonia in children - a metaanalysis and a review of pediatric lung imaging. Ultrasound Q. 2019;35(2): 157-163. 10.1097/RUQ.000000000000411
- Xia Y, Ying Y, Wang S, Li W, Shen H. Effectiveness of lung ultrasonography for diagnosis of pneumonia in adults: a systematic review and meta-analysis. *J Thorac Dis.* 2016;8(10):2822-2831. 10.21037/jtd.2016.09.38
- Long L, Zhao HT, Zhang ZY, Wang GY, Zhao HL. Lung ultrasound for the diagnosis of pneumonia in adults: a meta-analysis. *Medicine (Baltimore)*. 2017;96(3):e5713. <u>10.1097/MD.00000000005713</u>
- Llamas-Álvarez AM, Tenza-Lozano EM, Latour-Pérez J. Accuracy of lung ultrasonography in the diagnosis of pneumonia in adults: systematic review and meta-analysis. Chest. 2017;151(2):374-382. 10.1016/j.chest.2016.10.039
- Ticinesi A, Lauretani F, Nouvenne A, et al. Lung ultrasound and chest x-ray for detecting pneumonia in an acute geriatric ward. *Medicine (Baltimore)*. 2016;95(27):e4153. <u>10.1097/MD.000000000004153</u>
- Calvo-Cebrián A, Alonso-Roca R, Rodriguez-Contreras FJ, Rodríguez-Pascual MLN, Calderín-Morales MDP. Usefulness of lung ultrasound examinations performed by primary care physicians in patients with suspected COVID-19. J Ultrasound Med. 2021;40(4):741-750. <u>10.1002/jum.15444</u>
- Struyf T, Deeks JJ, Dinnes J, et al; Cochrane COVID-19 Diagnostic Test Accuracy Group. Signs and symptoms to determine if a patient presenting in primary care or hospital outpatient settings has COVID-19 disease. Cochrane Database Syst Rev. 2020;7(7):CD013665. <u>10.1002/14651858.CD013665.pub2</u>
- 19. Lhopitallier L, Kronenberg A, Meuwly JY, et al. Procalcitonin and lung ultrasonography point-of-care testing to decide on antibiotic prescription in patients with lower respiratory tract infection in primary care: protocol of a pragmatic cluster randomized trial. *BMC Pulm Med.* 2019;19(1):143. 10.1186/s12890-019-0898-3

ANNALS OF FAMILY MEDICINE + WWW.ANNFAMMED.ORG + VOL. 20, NO. 3 + MAY/JUNE 2022

- Ellington LE, Gilman RH, Chavez MA, et al; Lung Ultrasound for Pneumonia Assessment (LUPA) Study Investigators. Lung ultrasound as a diagnostic tool for radiographically-confirmed pneumonia in low resource settings. *Respir Med.* 2017;128:57-64. 10.1016/j.rmed.2017.05.007
- Chavez MA, Naithani N, Gilman RH, et al. Agreement between the World Health Organization algorithm and lung consolidation identified using pointof-care ultrasound for the diagnosis of childhood pneumonia by general practitioners. *Lung.* 2015;193(4):531-538. 10.1007/s00408-015-9730-x
- 22. Tsou PY, Chen KP, Wang YH, et al. Diagnostic accuracy of lung ultrasound performed by novice versus advanced sonographers for pneumonia in children: a systematic review and meta-analysis. Acad Emerg Med. 2019;26(9): 1074-1088. 10.1111/acem.13818
- Volpicelli G, Elbarbary M, Blaivas M, et al; International Liaison Committee on Lung Ultrasound (ILC-LUS) for International Consensus Conference on Lung Ultrasound (ICC-LUS). International evidence-based recommendations for point-of-care lung ultrasound. *Intensive Care Med.* 2012;38(4):577-591. 10.1007/s00134-012-2513-4
- 24. Reissig A, Copetti R, Mathis G, et al. Lung ultrasound in the diagnosis and follow-up of community-acquired pneumonia: a prospective, multicenter, diagnostic accuracy study. Chest. 2012;142(4):965-972. 10.1378/chest. 12-0364
- 25. Ye X, Xiao H, Chen B, Zhang S. Accuracy of lung ultrasonography versus chest radiography for the diagnosis of adult community-acquired pneumonia: review of the literature and meta-analysis. *PLoS One.* 2015;10(6): e0130066. 10.1371/journal.pone.0130066
- 26. Bourcier JE, Paquet J, Seinger M, et al. Performance comparison of lung ultrasound and chest x-ray for the diagnosis of pneumonia in the ED. Am J Emerg Med. 2014;32(2):115-118. <u>10.1016/j.ajem.2013.10.003</u>
- Pagano A, Numis FG, Visone G, et al. Lung ultrasound for diagnosis of pneumonia in emergency department. *Intern Emerg Med.* 2015;10(7):851-854. 10.1007/s11739-015-1297-2
- Shah VP, Tunik MG, Tsung JW. Prospective evaluation of point-of-care ultrasonography for the diagnosis of pneumonia in children and young adults. JAMA Pediatr. 2013;167(2):119-125. 10.1001/2013.jamapediatrics.107
- Chavez MA, Shams N, Ellington LE, et al. Lung ultrasound for the diagnosis of pneumonia in adults: a systematic review and meta-analysis. *Respir Res.* 2014;15(1):50. 10.1186/1465-9921-15-50
- Liu XL, Lian R, Tao YK, Gu CD, Zhang GQ. Lung ultrasonography: an effective way to diagnose community-acquired pneumonia. *Emerg Med J.* 2015; 32(6):433-438. 10.1136/emermed-2013-203039

- Soldati G, Demi M, Smargiassi A, Inchingolo R, Demi L. The role of ultrasound lung artifacts in the diagnosis of respiratory diseases. *Expert Rev Respir Med.* 2019;13(2):163-172. 10.1080/17476348.2019.1565997
- 32. Lichtenstein DA, Mezière GA. Relevance of lung ultrasound in the diagnosis of acute respiratory failure: the BLUE protocol. Chest. 2008;134(1):117-125. 10.1378/chest.07-2800
- Lissaman C, Kanjanauptom P, Ong C, Tessaro M, Long E, O'Brien A. Prospective observational study of point-of-care ultrasound for diagnosing pneumonia. Arch Dis Child. 2019;104(1):12-18. <u>10.1136/archdischild-2017-314496</u>
- 34. Alzahrani SA, Al-Salamah MA, Al-Madani WH, Elbarbary MA. Systematic review and meta-analysis for the use of ultrasound versus radiology in diagnosing of pneumonia. *Crit Ultrasound J.* 2017;9(1):6. <u>10.1186/</u> s13089-017-0059-y
- Nazerian P, Volpicelli G, Vanni S, et al. Accuracy of lung ultrasound for the diagnosis of consolidations when compared to chest computed tomography. *Am J Emerg Med.* 2015;33(5):620-625. <u>10.1016/j.ajem.2015.01.035</u>
- 36. Yan C, Hui R, Lijuan Z, Zhou Y. Lung ultrasound vs. chest x-ray in children with suspected pneumonia confirmed by chest computed tomography: a retrospective cohort study. *Exp Ther Med.* 2020;19(2):1363-1369. <u>10.3892/</u> etm.2019.8333
- Iorio G, Capasso M, Prisco S, et al. Lung ultrasound findings undetectable by chest radiography in children with community-acquired pneumonia. *Ultra*sound Med Biol. 2018;44(8):1687-1693. 10.1016/j.ultrasmedbio.2018.04.007
- Jones BP, Tay ET, Elikashvili I, et al. Feasibility and safety of substituting lung ultrasonography for chest radiography when diagnosing pneumonia in children: a randomized controlled trial. Chest. 2016;150(1):131-138. <u>10.1016/j.</u> chest.2016.02.643
- Orso D, Ban A, Guglielmo N. Lung ultrasound in diagnosing pneumonia in childhood: a systematic review and meta-analysis. J Ultrasound. 2018;21(3): 183-195. 10.1007/s40477-018-0306-5
- Xin H, Li J, Hu HY. Is lung ultrasound useful for diagnosing pneumonia in children?: A meta-analysis and systematic review. *Ultrasound Q.* 2018;34(1): 3-10. 10.1097/RUQ.00000000000330
- Pietersen PI, Madsen KR, Graumann O, Konge L, Nielsen BU, Laursen CB. Lung ultrasound training: a systematic review of published literature in clinical lung ultrasound training. Crit Ultrasound J. 2018;10(1):23. <u>10.1186/</u> <u>\$13089-018-0103-6</u>
- Marini TJ, Castaneda B, Baran T, et al. Lung ultrasound volume sweep imaging for pneumonia detection in rural areas: piloting training in rural Peru. J Clin Imaging Sci. 2019;9:35. 10.25259/JCIS_29_2019

ANNALS OF FAMILY MEDICINE + WWW.ANNFAMMED.ORG + VOL. 20, NO. 3 + MAY/JUNE 2022

